

CLINICAL IMAGE

A stone in the brain

Nayil Khurshid

Department of Neurosurgery, SKIMS

A variety of intracranial tumors exhibit different forms of calcification. The common tumors are enlisted below.

- 1. Oligodendroglioma
- 2. Desmoplastic infantile astrocytoma and ganglioglioma
- 3. Ganglioglioma
- 4. Dysembryoplastic neuroepithelial tumor (DNET)
- 5. Atypical teratoid-rhabdoid tumor
- 6. Pilocytic astrocytoma
- 7. Pineoblastoma/Pineocytoma
- 8. Pineal germinoma
- 9. Central neurocytoma
- 10. Choroid plexus papilloma

Conflict of interest: None.

Funding: None.

Written informed consent: Taken.



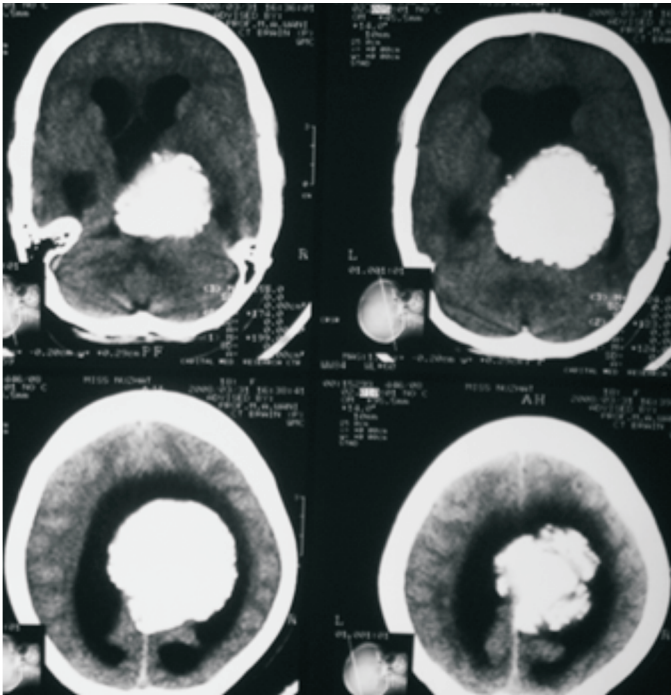

Access this article online



Website:
www.jmsskims.org

DOI:
<https://doi.org/10.33883/jms.v26i1.1270>

Correspondence:

Dr. Nayil Khurshid, MS
Professor, Department of Neurosurgery, SKIMS
Email: nayil.khursheed@skims.ac.in

How to cite this article: Khurshid N. A stone in the brain. JMS 2023; 26(1)45

Received: 2023-03-27 Accepted: 2023-03-31